

Case 1

32y/o Female - Marketing Exec



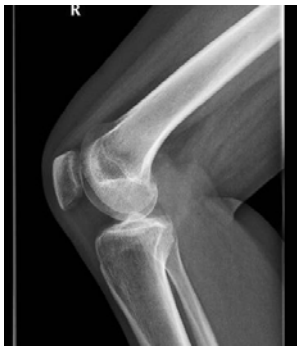

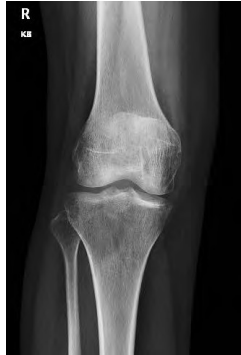

1

Medial Osteochondral Defect

Weight Bearing Area



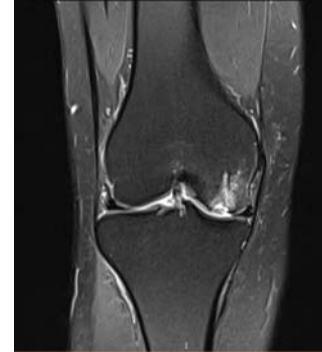

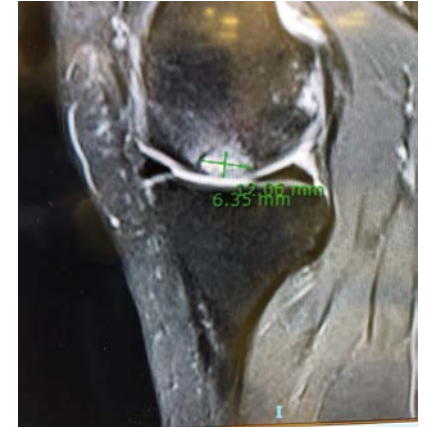

2

Arthroscopy Findings

Soft cartilage



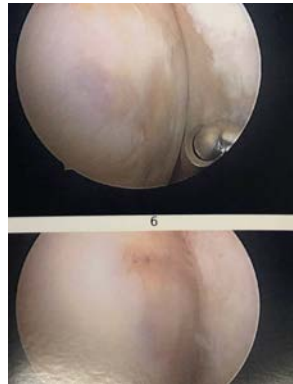

3



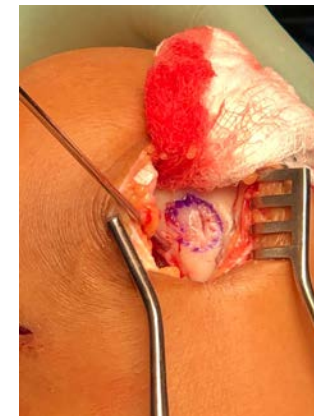

4

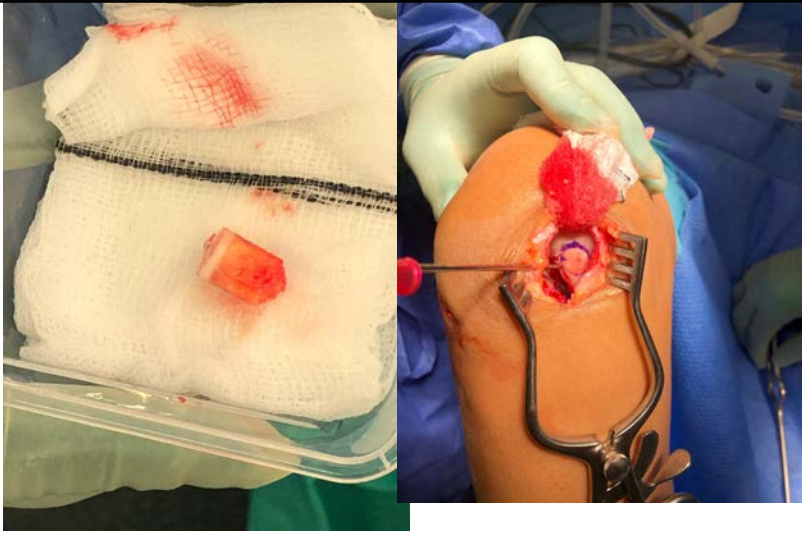

5

Case 2

6

43_{y/o} Male
Bilateral Anterior knee Pain



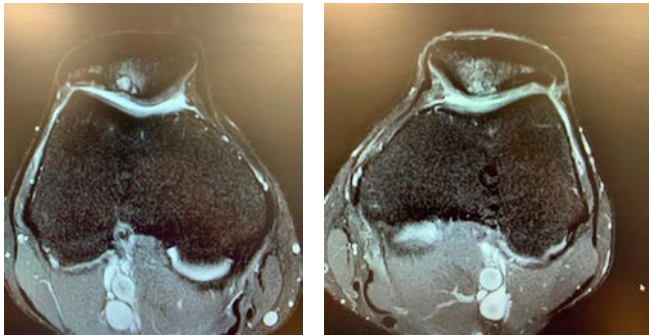

7



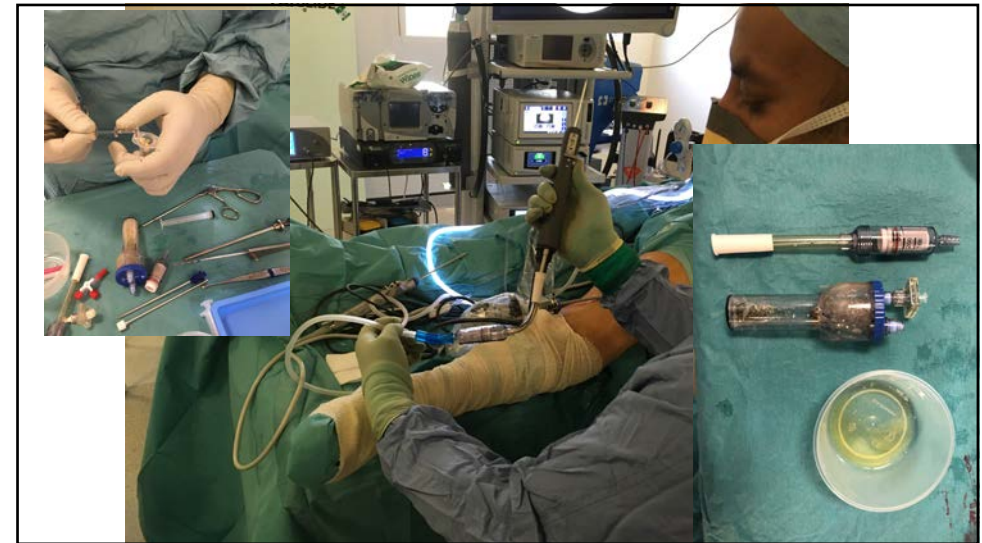

8

Subchondroplasty



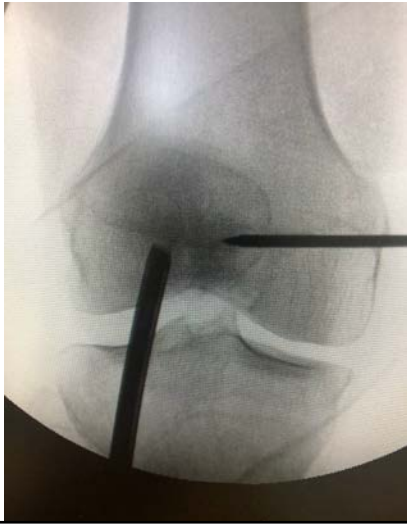

9

Case 3

10

19_{y/o} female

Bilateral Hip/groin Pain

Hx Sickle cell disease



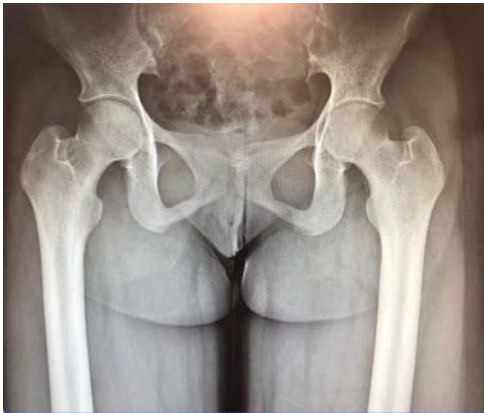

11



12



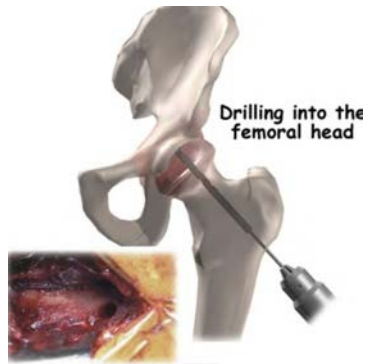

13



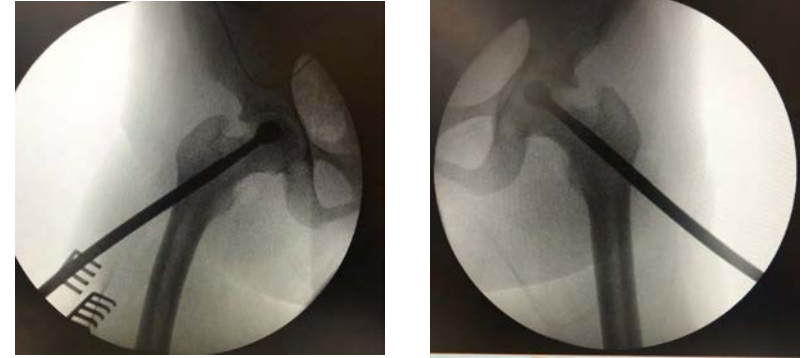

14



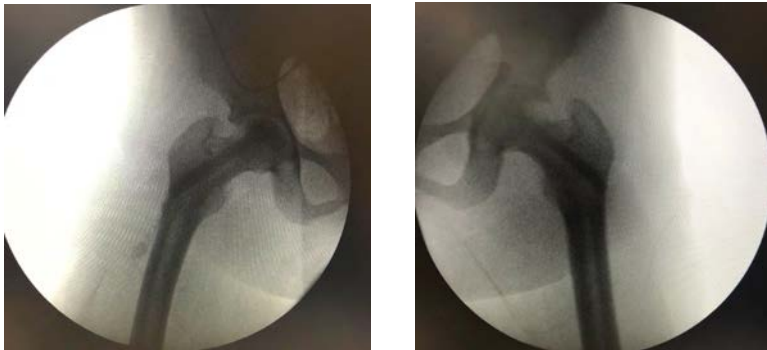

15